



## Research Article

## CARDIOPROTECTIVE ACTIVITY OF LEAVES OF KIGELIA AFRICANA ON ISOPRENALINE INDUCED MYOCARDIAL INFARCTION

Honi Yalu<sup>1\*</sup>, Nagarathna P. K. M<sup>2</sup>, Lokesh Ranjan mondal<sup>1</sup>

<sup>1</sup>M. Pharma Student, <sup>2</sup>Assistant Professor, Department of Pharmacology, Karnataka College of Pharmacy, Bangalore, Karnataka, India.

Received on: 28/02/2015

Revised on: 17/03/2015

Accepted on: 26/03/2015

### ABSTRACT

*Kigelia Africana* is an herbal medicinal plant and it is used to cure different disorders. The present study was involved in cardioprotective activity of leaves of *Kigelia Africana* on ISO induced myocardial injury. Male wistar rats are divided into five groups of six animals each. All the grouped rats were pre-treated with the extract and standard (propranolol 10 mg/kg) either s.c. or orally for eight days. Then, they were given 5.25 and 8.5 mg/kg isoproterenol s.c. on two consecutive days. Early treatment with extract of *Kigelia Africana* 100mg/kg, 200 mg/kg showed significant decrease in level of serum marker enzymes aspartate transaminase (AST), lactate dehydrogenase (LDH), alanine transaminase (ALT), alkaline phosphatase (ALP), changes in the oxidative stress markers like lipid peroxidase (LPO), glutathione (GSH), catalase (CAT), and superoxide dismutase (SOD) caused by ISO (5.25 and 8.5 mg/kg). The defence action of leaves of *Kigelia Africana* concluded by observing histopathology and are more consistent at 200mg/kg. Hence, we conclude that pre-treatment with extract of leaves of *Kigelia Africana* more barrier against the ISO induced myocardial injury.

**KEYWORDS:** Cardioprotective, Isoproterenol, *Kigelia Africana*, Antioxidant, Myocardial ischemia.

### INTRODUCTION

Myocardial infarction is ischemic necrosis of portion of myocardium due to sudden occlusion of branch of coronary artery. It is the one of serial cause of the death in US and other developed countries. Main risk factors for the MI is the atherosclerosis of coronary artery<sup>1</sup>, calcium reduction, generation of free radicals, oxidative metabolism of catecholamines, these oxidative products impact on the cardiac myocytes membrane and also depress the cardiac contractile function, prior to which damage in the mitochondria, sarcotubular system and contractile functions<sup>2</sup>. Previous literature has shown that ISO causes the cardiotoxicity by increasing the generation of free radicals via a different oxidative products<sup>3</sup>. These oxidative free radicals may increase the membrane permeability by promoting the lipid peroxidation, which leads to the cardiac injury<sup>4</sup>. *Kigelia Africana* (Lam) Benth (*Bignoniaceae*) is widespread across India and Africa and is found in most wet savannah and river line areas. Growing over 20 m high, it is semi-deciduous with grey-brown smooth bark<sup>4</sup>. The

fruits are large grey-green "sausages" about 30- 60 cm long which hang on stalks from the tree. The fresh fruit is poisonous and strongly purgative; for safety reasons, fruits are best prepared for consumption by drying, roasting and fermentation. Each fruit weighs between 5 - 10 kg. It is found as a weed throughout India, universally in wild state in Himachal Pradesh, Bihar, and Orissa. Constituent an Ayurvedic preparation "*Dahughnavati*" which is one of the successful antifungal formulations.<sup>5, 6</sup> It is a well known Ayurvedic medicinal plant as a laxative, antiperiodic and is useful for leprosy, ringworm, bronchitis, and cardiac disorders, ophthalmic, skin diseases, cough, hepatic disorder, liver tonic, haemorrhoids. It was reported that leaves of *Kigelia Africana* has antioxidant activity and contain many active substances including chryso phenol, emodin, rhein etc.<sup>7</sup> Many medicinal properties such as antimicrobial, antihepatotoxic antimutagenic and Immunomodulatory activities have been attributed to this plant.

**Table 1: Botanical Classification of *Kigelia africana***

<b>Kingdom</b>	<b>Plantae</b>
Subkingdom	Tracheobionta
Superdivision	Spermatophyta
Division	Magnoliophyta
Class	Magnoliopsida
Subclass	Asteridae
Order	Scrophulariales
Family	Bignoniaceae
Genus	<i>Kigelia</i> DC
Species	<i>Kigelia africana</i>

**MATERIALS AND METHODS**

**Acute Toxicity Test:** Acute toxicity test of leaves of *Kigelia Africana* was done by following OPPTS guidelines by up and down method. Plant material: *Kigelia Africana* was collected from Tirupathi located in Chittoor district of Andhra Pradesh.

**Preparation of Extracts:** Powdered leaves were subjected to successive extraction in a Soxhlet extractor with methanol. The extract obtained was concentrated in a rotary shaker evaporator to dryness to get a constant weight.

**Experimental Animals:** In-house laboratory bred healthy male albino rats of Wistar strain weighing 150-220g were included for the study. Animals were housed in polypropylene cages on clean paddy husk bedding. Animals were maintained under controlled temperature at 25°C ± 2°C with 12hr light/dark cycle. All animals were a free access to food and water *ad libitum*.

**Administration of Drug:** The extract was suspended in 1% w/v CMC and the suspension was given orally to the animals once daily for seven days. Two doses were selected depending

on the toxicity profile of the extract upon the oral treatment.

**Methodology:**

Male Wistar rats were divided into 5 groups, each group have six animals.

**Group 1:** Normal control

**Group 2:** Animals were treated with isoproterenol (5.25 and 8.5 mg/kg).

**Group 3:** Animals were treated with standard drug (propranolol 10 mg/kg)

**Group 4:** Animals were treated with test drug (100 mg/kg)

**Group 5:** Animals were treated with test drug (200 mg/kg)

All the grouped rats were pre-treated with the extract and standard either s.c. or orally for eight days. Then, they were given 5.25 and 8.5 mg/kg isoproterenol s.c. on two consecutive days. Symptoms and mortality in each group are recorded and compared with those of rats given isoproterenol alone. Forty-eight hours after the first isoproterenol administration, the rats are sacrificed and autopsied. The hearts are removed and weighed, and frontal sections embedded for histological examination. Biochemical assessment marker enzymes in serum. Twelve hours after the second injection of ISO, the animals were sacrificed by cervical decapitation, blood was collected and the heart was dissected out. The serum was separated immediately by cold centrifugation and used for determination of the myocardial infarction marker enzymes LDH, AST, ALT, and ALP along with serum total cholesterol, triglycerides, LDL, and HDL. Statistical analysis can be carried out by one way ANOVA method.

**Table 2: Effect of leaves of *Kigelia Africana* on plasma total cholesterol, TG, LDL, HDL, AST, ALT, ALP, levels in ISO induced myocardial necrosis in rats**

S.No	Treatment group	LDH U/L	TG mg/dL	TC mg/dL	LDL mg/dL	HDL mg/dL	AST IU/L	ALT IU/L	ALP IU/L
1.	Normal control	211.8 ± 10.5	91.1 ± 0.69*	219.0 ± 1.69***	180.3 ± 1.51***	44.5 ± 0.8***	16.6 ± 1.59***	26.5 ± 1.54***	109.6 ± 1.180**
2.	Isoprenaline treated 5.25 & 8.5 mg/kg	299.6 ± 2.92	104.2 ± 1.18***	240.8 ± 0.95***	199.2 ± 0.68***	41.1 ± 0.0***	40.9 ± 2.05***	48.9 ± 1.22***	198.6 ± 13.26**
3.	Propranolol treated 10 mg/kg	217.0 ± 4.16	80.5 ± 1.10	217.5 ± 2.95	140.5 ± 3.02	54.1 ± 0.0***	15.3 ± 1.57	16.2 ± 0.68	91.3 ± 20.5
4.	<i>Kigelia Africana</i> 100 mg/kg	265.4 ± 10.89***	140.8 ± 0.92**	236.0 ± 0.81***	190.8 ± 0.65***	30.8 ± 1.61	59.3 ± 1.2**	55.8 ± 1.03***	290.5 ± 10.46**
5.	<i>Kigelia Africana</i> 200 mg/kg	239.7 ± 8.67***	96.6 ± 1.14***	225.1 ± 1.5**	170.4 ± 1.4***	49.5 ± 0.41	32.6 ± 1.9***	40.7 ± 1.38***	140.3 ± 10.24*

Data was analysed using one way ANOVA followed by Dunnett's *t* test. \*P<0.05, \*\*P<0.01, \*\*\*P<0.001. n = 6

**Graph 1: LDH effect of leaves of *Kigelia Africana* in ISO induced myocardial necrosis in rats**



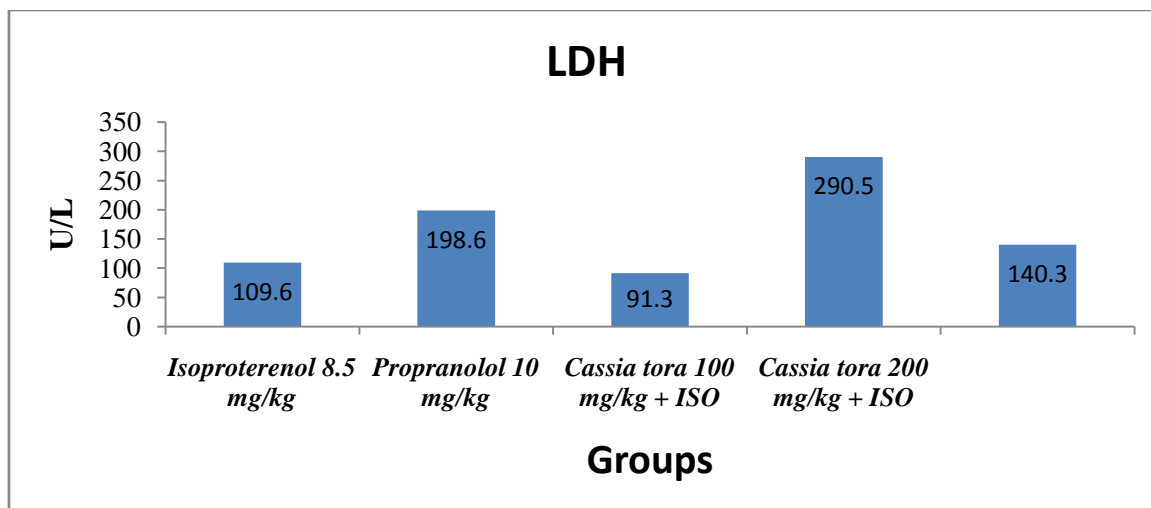

ISO and pre-treated with leaves of *Kigelia Africana* group (200mg/kg, b.w. p.o) showed significant reduction in LDH ( $P < 0.001$ ) levels when compared to ISO-treated group.

**Graph 2: TGs in effect of leaves of *Kigelia Africana* in ISO induced myocardial necrosis in rats**

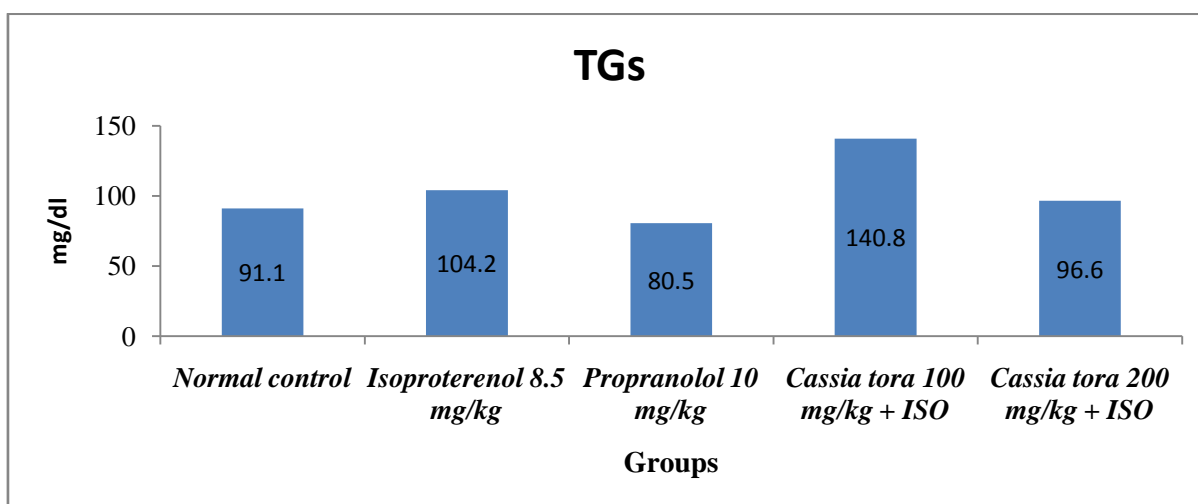

ISO and pre-treated with leaves of *Kigelia Africana* group (200mg/kg, b.w. p.o) showed significant reduction in triglycerides ( $P < 0.001$ ) activities when compared to ISO-treated group.

**Graph 3: LDL effect of *Kigelia Africana* in ISO induced myocardial necrosis in rats**



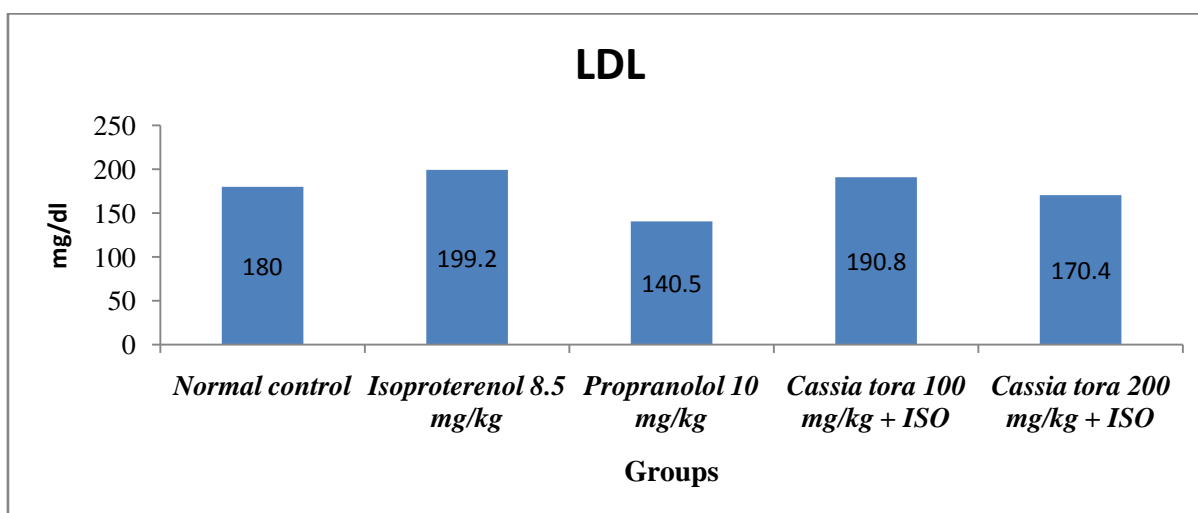

ISO and pre-treated with leaves of *Kigelia Africana* group (200mg/kg, b.w. p.o) showed significant reduction in LDL-cholesterol ( $P < 0.001$ ) activities when compared to ISO-treated group.

**Graph 4: HDL effect leaves of *Kigelia Africana* in ISO induced myocardial necrosis in rats**

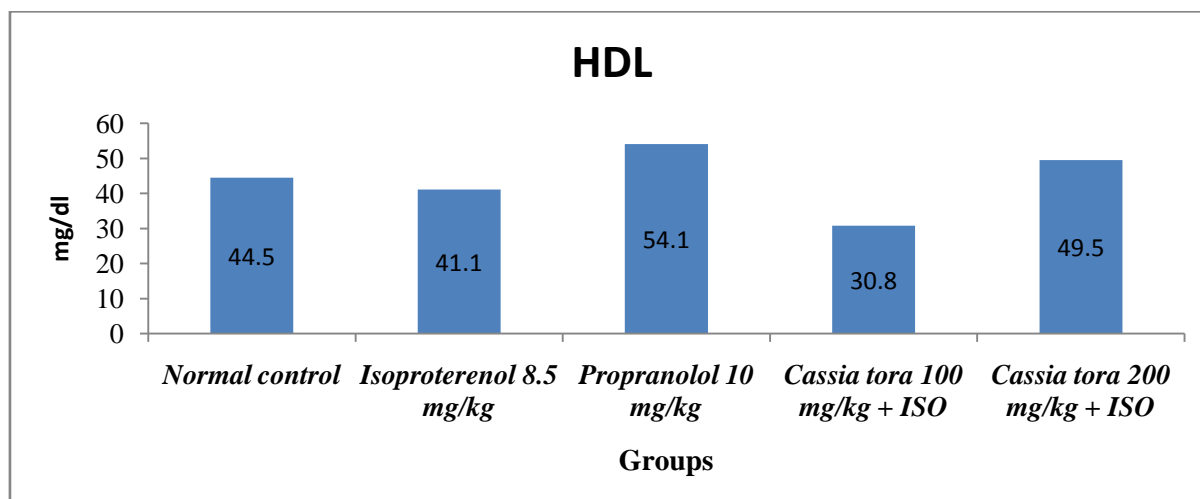

ISO and pre-treated with leaves of *Kigelia Africana* group (200mg/kg, b.w. p.o) showed significant increase in HDL- cholesterol ( $P < 0.001$ ) activities when compared to ISO-treated group.

**Graph 5: Cholesterol leaves of *Kigelia Africana* in ISO induced myocardial induced necrosis in rats**

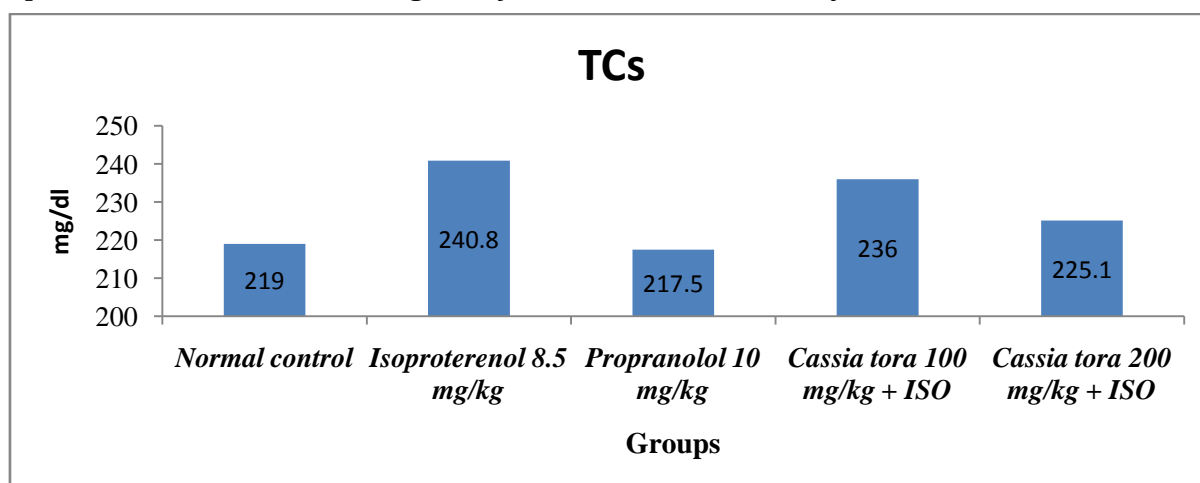

ISO and pre-treated with leaves of *Kigelia Africana* group (200mg/kg, b.w. p.o) showed significant reduction in cholesterol ( $P < 0.001$ ) activities when compared to ISO-treated group.

**Graph 6: AST effect of leaves of *Kigelia Africana* in ISO induced myocardial necrosis rats**

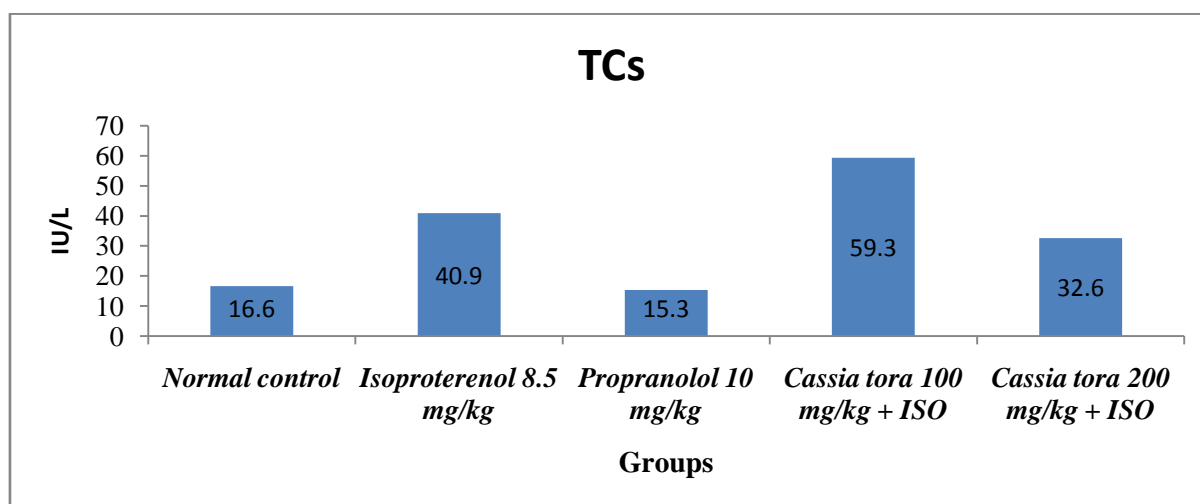

ISO and pre-treated with leaves of *Kigelia Africana* group (200mg/kg, b.w. p.o) showed significant reduction in AST ( $P < 0.001$ ) activities when compared to ISO-treated group

**Graph 7: ALT effect of leaves of *Kigelia Africana* in ISO induced myocardial necrosis in rats**



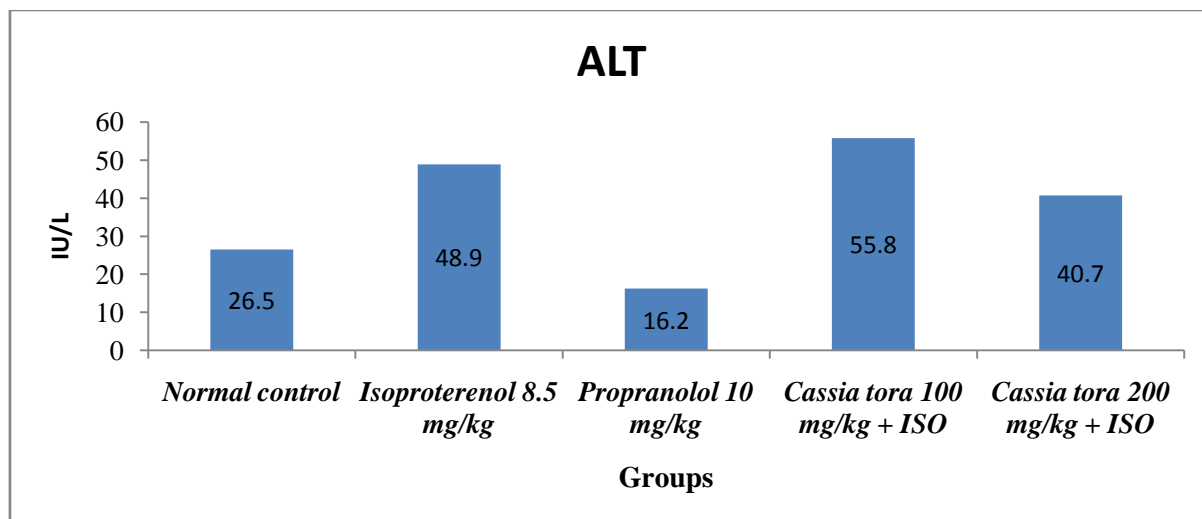

ISO and pre-treated with of *Kigelia Africana* (200mg/kg, b.w. p.o) showed significant reduction in ALT ( $P < 0.001$ ) activities when compared to ISO-treated group

**Graph 8: ALP effect of leaves of *Kigelia Africana* in ISO induced myocardial necrosis in rats**



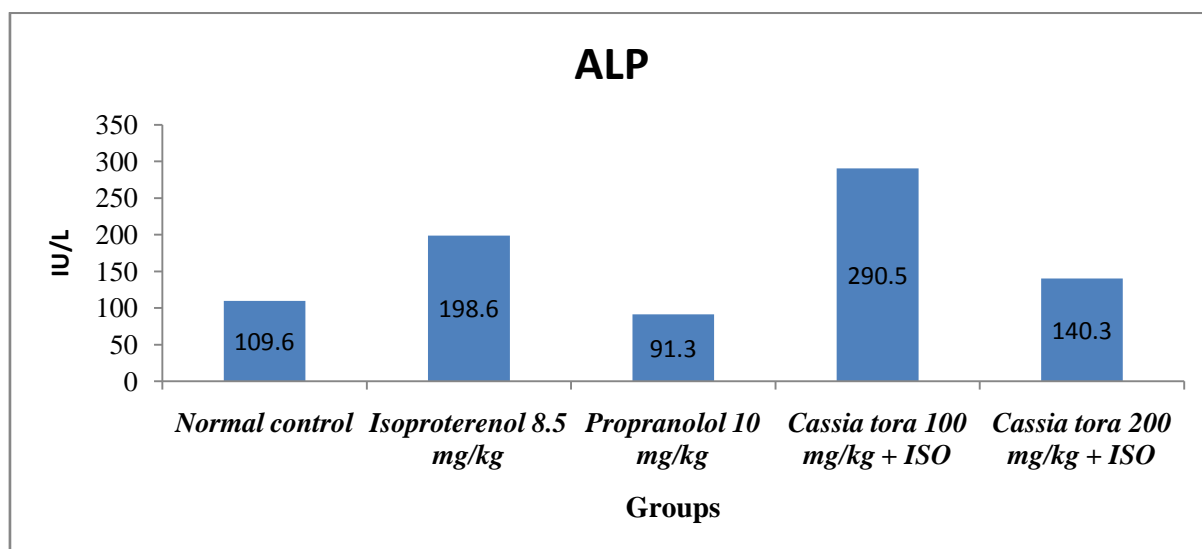

ISO and pre-treated with leaves of *Kigelia Africana* group (200mg/kg, b.w. p.o) showed significant reduction in ALP ( $P < 0.001$ ) activities when compared to ISO-treated group

## RESULTS

Section studied from the myocardium shows intact architecture comprising of cardiac muscle fibers with intervening vascular spaces and interstitium. The cardiac muscle fibers show integrity of myocardial cell membrane consisting of myofibrillar structure with striations and continuity with adjacent myofibrils.

The interstitial space appears within normal limits. Section studied from the myocardium shows haphazard arrangement of the cardiac muscle fibers. The cardiac muscle fibers show necrosis consisting of loss of integrity of myocardial cell membrane, myofibrillar structure with loss of striations and loss of continuity with adjacent myofibrils. The interstitial space appears

increased. There are seen scattered inflammatory infiltrations and some damaged vascular spaces amidst these cardiac muscle fibers. Section studied from the myocardium shows intact arrangement of the cardiac muscle fibers. These cardiac muscle fibers show intact integrity of myocardial cell membrane, myofibrillar structure with striations and continuity with adjacent myofibrils.

The interstitial space appears mildly increased at focal areas. There are seen mild inflammatory infiltrations and thrombosed vascular spaces amidst these cardiac muscle fibers. Section studied from the myocardium shows intact arrangement of the cardiac muscle

fibers. These cardiac muscle fibers show necrosis consisting of loss of integrity of myocardial cell membrane, myofibrillar structure with loss of striations and loss of continuity with adjacent myofibrils.

The interstitial space appears moderately increased at focal areas. There are seen some proliferating vascular spaces amidst these cardiac muscle fibers. Section studied from the myocardium shows intact arrangement of the cardiac muscle fibers. These cardiac muscle fibers show intact integrity of myocardial cell membrane, myofibrillar structure with striations and continuity with adjacent myofibrils. The interstitial space appears mildly increased at focal areas. There are seen congested vascular spaces amidst these cardiac muscle fibers.

## DISCUSSION

Reactive oxygen species (ROS) are formed at an accelerated rate in ISO-treated myocardium. Cardiac myocytes, endothelial cells, and infiltrating neutrophils contribute to this ROS production and can lead to cellular dysfunction and necrosis. 'Infarct-like' lesions are produced in the myocardium when injected with ISO. Myocardial necrosis induced by ISO is probably due to a primary action on the sarcolemmal membrane, followed by stimulation of adenylate cyclase, activation of Ca<sup>2+</sup> and Na<sup>+</sup> channels, exaggerated calcium inflow and excess of excitation-contraction coupling mechanism leading to energy consumption and cellular death. Free radicals generated by ISO, initiate lipid peroxidation of the membrane bound polyunsaturated fatty acids, leading to impairment of membrane structural and functional integrity. The metabolic damage of myocardium results in increase in the concentration of the marker enzymes like LDH, AST, and ALP. The CAT and SOD were increases while LPO increased in the myocardial homogenate of ISO administered rats indicating oxidative stress.

*Kigelia Africana* 200 mg/kg prevented the alterations in marker enzymes of myocardial infarction, and oxidative stress. Myofilament alterations such as myocytosis and myofibrillar degeneration are reported in ISO-treated rats. Cardiac sections of the ISO-treated animals showed infiltration of inflammatory cells and continuity in the muscle fiber was lacking suggesting an irreversible cell injury. Rats pre-treated with *Kigelia Africana* showed normal myofibrillar structures with striations and revealed a marked protection by the extract against myocardial necrotic damage.

Administration of ISO raised LDL cholesterol and decreased HDL cholesterol level in the serum. An increase in concentration of total cholesterol and LDL cholesterol, and a decrease in HDL cholesterol are associated with raised risk of myocardial infarction. High level of circulating cholesterol and its accumulation in heart tissue is accompanied with cardiovascular damage.

*Kigelia Africana* elevated HDL level and decreased LDL cholesterol level. There is a growing body of evidence from epidemiologic, clinical, and laboratory data indicating that elevated triglyceride levels are an independent risk factor for cardiovascular disease. Hypertriglyceridemic patients at a risk for cardiovascular disease often develop a lipoprotein profile characterized by elevated triglyceride, dense LDL, and low HDL cholesterol which causes myocardial membrane damage. Hypertriglyceridemia observed in ISO- treated rats is clinically reported in ischemic heart disease. Pre-treatment with *Kigelia Africana* prevented the elevation of triglycerides cholesterol and LDL in serum, signifying that the myocardial membrane is intact and not damaged.

As *Kigelia Africana* is rich in phytochemical constituents like flavonoids, polyphenols which are said to act as antioxidants. Based on these assumptions leaves of *Kigelia Africana* was used to study the Cardioprotective activity. LDH is a cytosolic enzyme, which is essentially present in all the tissues involved in glycolysis. From the damaged tissue it is released into the blood streams which become a definitive diagnostic and prognostic criterion. In ISO treated rats compared to control rats showed significant increase LDH, TG, TC, LDL, AST, ALT, ALP (299.6 ± 2.925, 104.7 ± 1.18, 240.8 ± 0.95, 199.27 ± 0.683, 40.9 ± 2.05, 48.9 ± 1.52, 198.0 ± 13.26) and significant decrease in HDL (41.136 ± 0.00). When ISO-treated rats compared to ISO and propranolol (217.0 ± 5.391, 80.5 ± 1.107, 217.5 ± 2.95, 104.5 ± 3.02, 15.3 ± 1.57, 16.2 ± 0.68, 91.3 ± 20.50) treated group showed significant decrease in LDH. ISO and pre-treatment of and flavonoids of leaves of *Kigelia Africana* (100mg/kg, b.w. p.o) (265.4 ± 14.39, 140.8 ± 0.768, 236.0 ± 0.69, 190.8 ± 0.984, 59.3 ± 1.16, 55.8 ± 0.87, 290.5 ± 10.86), HDL (30.8 ± 0.67) and 200mg/kg (239.7 ± 1.870, 96.6 ± 0.757, 225.1 ± 2.15, 170.4 ± 1.05, 32.6 ± 1.24, 40.7 ± 0.84, 140.3 ± 1.92), HDL (49.5 ± 1.96), showed significant reduction in the activity of serum LDH and significant increase in HDL levels compared to ISO-treated rats. This could be due to the protective effect of flavonoids of leaves of *kigelia*

*Africana* in myocardium thereby preventing the leakage of LDH.

## CONCLUSION

From the experimental studies, flavonoid of leaves of *kigelia Africana* administered at two different doses (100mg/kg and 200mg/kg) showed dose dependent Cardioprotective activity. *Kigelia Africana* 200 mg/kg prevented the alterations in marker enzymes of myocardial infarction, oxidative stress and showed normal myofibrillar structures with striations and revealed a marked protection by the extract against myocardial necrotic damage. *Kigelia Africana* elevated HDL level and decreased LDL cholesterol level. The higher dose 200mg/kg showed significant Cardioprotective activity compared to lower dose 100 mg/kg.

## ACKNOWLEDGEMENT

Authors are thanks full the department of pharmacology, Karnataka college of Pharmacy, Bangalore, Karnataka, India.

## REFERENCES

- Pantely GA, Bristow JD. Ischemic cardiomyopathy. Prog Cardiovasc Dis. 1984; 27: 95-114.
- Rona G. Catecholamine cardiotoxicity. J Mol Cell Cardiol. 1985; 17: 291-306.
- Singal PK, Yates JC, Beamish RE, et al. Influence of reducing agents on adrenochrome induced changes in the heart. Arch Pathol Lab Med. 1981; 105: 664-669.
- Noronha-Dutra AA, Steen-Dutra EM, Woolf N. Epinephrine-induced cytotoxicity of rat plasma. Its effects on isolated cardiac myocytes. Lab Invest. 1988; 59: 817-823.
- Acharya TK, Chatterjee IB. Isolation of chrysophanic acid-9-anthrone, the major antifungal principle of *Kigelia Africana*, Lloydia, 38, 1975; 218-220.
- Hatano T, Uebayashi H, Ito H, Shiota S, Suchiya T, Yoshida T. Phenolic constituents of *kigelia Africana* seeds and antibacterial effects of some naphtholones and anthraquinone on methicillin-resistant staphylococcus aureus, chemical and pharmaceutical bulletin (tokyo), 47, 1999; 121-1127.
- Huang KC. Anti hypercholesterolemic herbs. In: the pharmacology of Chinese herbs. CRC press, Boca Raton, FL. 1993; p. 103.
- Bhargava AS, Preus M, Khater AR, Günzel P (1990) Effect of iloprost on serum creatine kinase and lactate dehydrogenase isoenzymes after isoprenaline-induced cardiac damage in rats. *Arzneim Forsch/Drug Res.* 40: 248-252.
- Raju K, Balaraman R, Hari Prasad, Vinoth Kumar M, Ali A. Cardioprotective effect of *Momordica cymbalaria* Fenzl in rats with isoproterenol-induced myocardial injury. *Journal of clinical and diagnostic research* [serial online] 2008 February [cited: 2008 February 4]; 2: 699-705.
- Patel V, Upananlawar A, Zalawadia R, Balaraman R. Cardioprotective effect of melatonin against isoproterenol induced myocardial infarction in rats: A biochemical, electrocardiographic and histoarchitectural evaluation. *European journal of pharmacology* 2010; 644: 160-68.
- Gupta R and Gupta A. Ayurveda, cholesterol and coronary heart disease. *S. Asian J. Preventive Cardiol.* [Internet]. [cited 2011 Feb 28]. Available from: [http://www.sajpc.org/vol6/vol6\\_3\\_4/ayurvedacholesterol.htm](http://www.sajpc.org/vol6/vol6_3_4/ayurvedacholesterol.htm)
- Dhalla NS, Elmoselhi AB, Hata T and Makino N. Status of myocardial antioxidants in ischemia-reperfusion injury. *Cardiovascular Research* 2002; 47: 446-56.
- Maxwell S and Lip G. Reperfusion injury: A review of the pathophysiology, clinical manifestations and therapeutic options. *International Journal of Cardiology* 1997; 58: 95-117.
- Murray CJ, Lopez AD. Evidence-based health policy-lessons from the Global Burden of Disease Study. *Science* 1996; 274: 740-3.
- Insull W. The pathology of atherosclerosis: plaque development and plaque responses to medical treatment. *The American Journal of Medicine* 2009; 122(1): 2-14.
- Hearse DJ. Prospects for antioxidant therapy in cardiovascular medicine. *Am J Med* 1991; 91: 118S-21S.
- Rao PR, Kumar VK, Viswanath RK, Subbaraju GV. Cardioprotective activity of alcoholic extract of *Tinospora cordifolia* in ischemia-reperfusion induced myocardial infarction in rats. *Biol Pharm Bull* 2005; 28: 2319-22.

18. Bernier M, Manning AS, Hearse DJ. Reperfusion arrhythmias: Dose-related protection by anti-free radical interventions. Am J Physiol 1989; 256:H1344-H52.
19. Hansen PR. Myocardial reperfusion injury: Experimental evidence and clinical relevance. Eur Heart J 1995;16:734-40.
20. Ferrari R, Alfieri O, Curello S, et al. Occurrence of oxidative stress during reperfusion of the human heart. Circulation 1990;81:201-11.

**Cite this article as:**

Nagarathna P. K. M, Honi Yalu, Lokesh Ranjan mondal. Cardioprotective Activity of Leaves of Kigelia Africana on Isoprenaline Induced Myocardial Infarction. International Journal of Ayurveda and Pharma Research. 2015;3(3):44-53.

**Source of support: Nil, Conflict of interest: None Declared**

**\*Address for correspondence**

**Honi Yalu**

M. Pharma student  
Department Of Pharmacology  
Karnataka College of pharmacy  
Bangalore 560064, Karnataka,  
India.

Email: [honiyalu@gmail.com](mailto:honiyalu@gmail.com)

Ph: +918892870411





**PHOTOGRAPHS**



**Fig 1: *Kigelia africana* tree**



**Fig 2: *Kigelia africana* Leaves**



**Fig 3: Male Wistar rats**



**Fig 4: Soxhlet extractor**

**HISTOPATHOLOGY**

Normal control

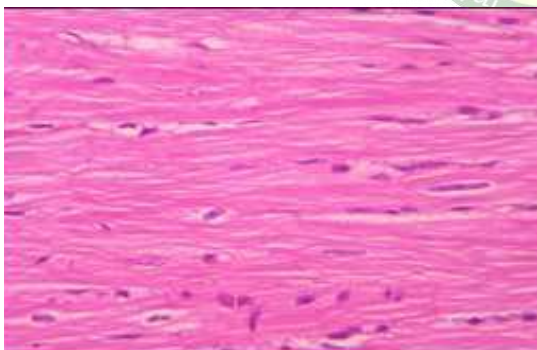

**Fig.1 [H&E, x400]**



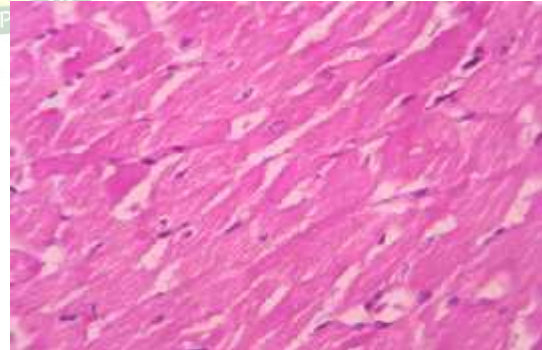

**Fig.1 [H&E, x400]**

Diseased Control



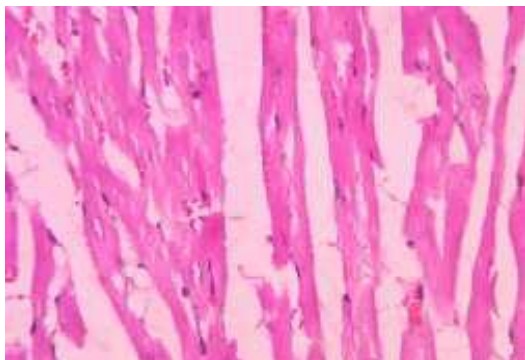

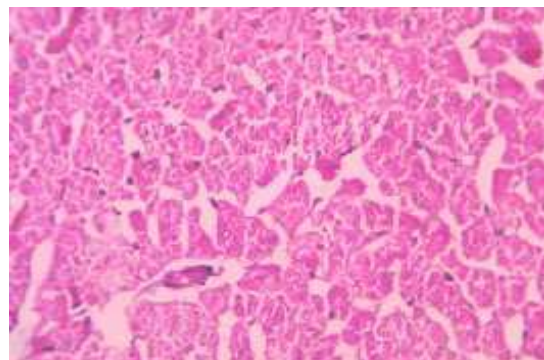

**Fig.2 [H&E, x400]**

**Fig.2 [H&E, x400]**

**Standard**



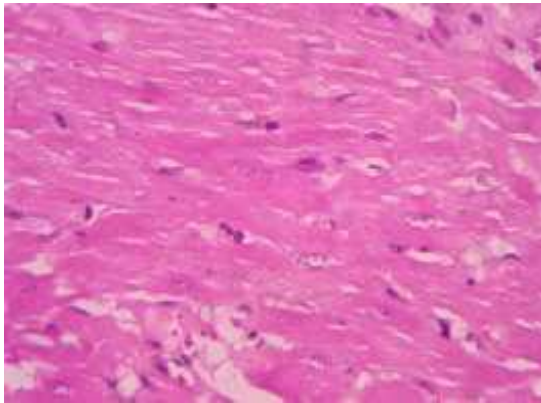

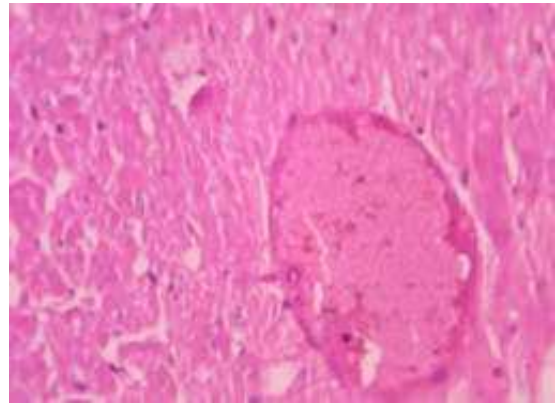

**Fig.3 [H&E, x400]**

**Fig.3 [H&E, x400]**

**Kigelia Africana 100mg/kg**



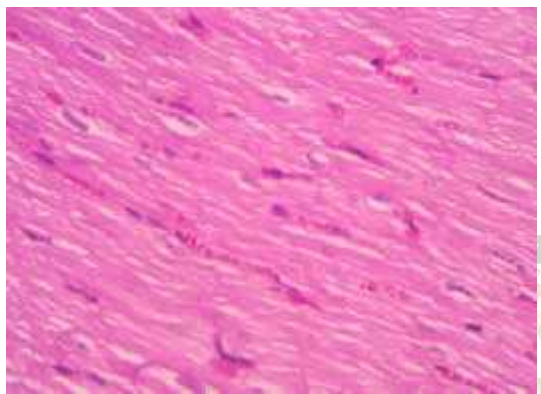

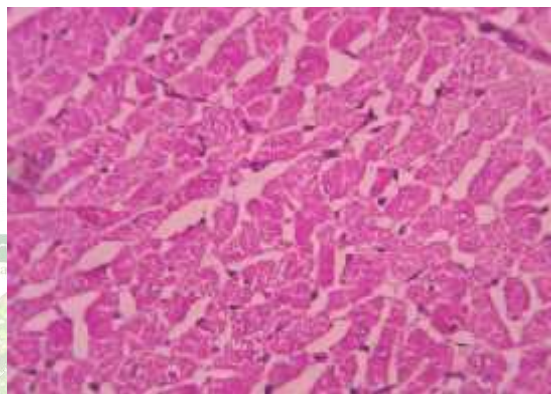

**Fig.4 [H&E, x400]**

**Fig.4 [H&E, x400]**

**Kigelia Africana 200 mg/kg**



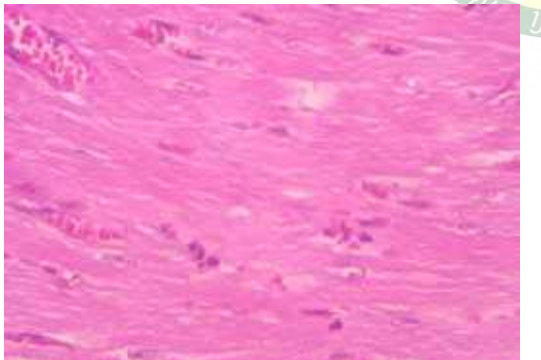

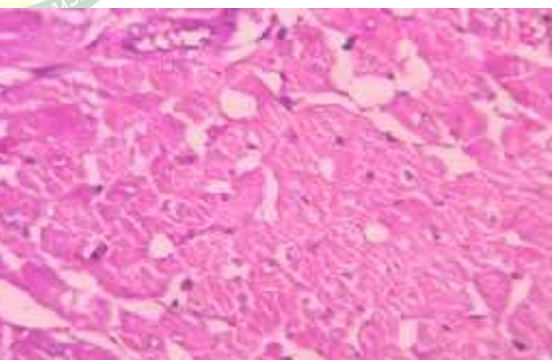

**Fig.5 [H&E, x400]**

**Fig.5 [H&E, x400]**